1.3.1 Bacterial Kidney Disease

Diane G. Elliott

U. S. Geological Survey, Western Fisheries Research Center 6505 NE 65th Street Seattle, WA 98115 206/526-6282 dgelliott@usgs.gov

This chapter is a revision of Elliott, D. G. 2012. Bacterial kidney disease. *In* AFS-FHS (American Fisheries Society-Fish Health Section. FHS Blue Book: suggested procedures for the detection and identification of certain finfish and shellfish pathogens, 2016 edition. AFS-FHS, Bethesda, Maryland.

A. Name of the Disease and Etiological Agent

Bacterial kidney disease (BKD) is caused by Renibacterium salmoninarum.

B. Known Geographical Range and Host Species of the Disease

1. Geographical Range

This disease is found in North America, Chile, Europe (including Iceland), and Japan.

2. Host Species

All fishes in the family Salmonidae are considered susceptible (Elliott et al. 2014). Among nonsalmonids, clinical BKD has been reported in cultured ayu *Plecoglossus altivelis* (family Plecoglossidae) (Nagai and Iida 2002), and the bacterium also has been isolated from kidneys, but not blood, of sea lampreys *Petromyzon marinus* (Petromyzontidae) (Eissa et al. 2006). In addition, experimental infections have been established in sablefish *Anoplopoma fimbria* (Bell et al. 1990), and Pacific herring *Clupea pallasii* (Traxler and Bell 1988; Evelyn 1993).

C. Epizootiology

Renibacterium salmoninarum can be transmitted both vertically and horizontally, and the bacterium has been detected in both wild fish and hatchery populations (see reviews in Evelyn 1993; Fryer and Lannan 1993; Pascho et al. 2002). Infections can occur at any life stage in a salmonid population, but clinical signs of disease are uncommon in fish less than six months old (Evelyn 1993). Bacterial kidney disease occurs over a wide range of temperatures. Mortality has been reported in experimentally infected salmonids at temperatures between 4°C and 20.5°C, with the disease progressing most rapidly at the higher temperatures tested (e.g. 15.0 to 20.5°C) (Sanders et al. 1978). However, the highest mortality is often

observed at cooler water temperatures (e.g. 7 to 12° C), depending on fish species and temperature regime (Sanders et al. 1978; Jones et al. 2007; Purcell et al. 2016). Fish cultural practices may influence the progress of the disease in a hatchery (reviewed by Elliott et al. 1989; Pascho et al. 2002). For example, there are indications that certain components of diets fed to hatchery salmonids may decrease their susceptibility to BKD, but further research is needed to define precisely the relation between diet and BKD susceptibility. Anadromous salmonids that are infected with *R. salmoninarum* in fresh water may continue to die of BKD after entry into seawater (Fryer and Sanders 1981; Elliott et al. 1995). Infected salmonid populations are believed to be the principal reservoir of infection (Wiens 2011).

D. Disease Signs

1. Behavioral Changes

Acute and subacute forms of BKD occur only sporadically; more typically the course of the disease is chronic. Diseased fish may show no behavioral changes or may exhibit loss of appetite (Pirhonen et al. 2000) and lethargy.

2. External Gross Signs

External and internal disease signs and histopathological changes in fish affected by BKD have been reviewed by several authors (e.g. Ferguson 2006; Bruno et al. 2013; Elliott 2017). The external clinical signs of BKD are not pathognomonic. Fish may appear normal or they may show one or more of the following signs: exophthalmos (Figure 1), abdominal distension (Figure 2), pale gills associated with anemia, skin petechiation or hemorrhages at the bases of fins or near the vent, skin vesicles filled with clear, bloody or turbid fluid, shallow skin ulcers, large abscesses or cystic cavities that extend into the skeletal muscle. Although BKD is generally considered to be a systemic infection, more localized forms may occur, such as postorbital infections in Pacific salmon (Figure 2), and the superficial pustulous dermatitis known as "spawning rash" in rainbow trout (Figure 3).



Figure 1. Exophthalmos and swollen narial tissues in juvenile Chinook salmon *Oncorhynchus tshawytscha* affected by BKD. Many fish in this population had focal BKD lesions associated with coded-wire tags injected into the snouts. Photo credit Ron Pascho.



Figure 2. Abdominal distension associated with ascites in a juvenile Chinook salmon affected by BKD. Photo credit Ron Pascho.



Figure 3. Lateral view (top) and ventral view (bottom) of an adult Chinook salmon with dermatitis ("spawning rash") caused by *R. salmoninarum*.

3. Internal Gross Signs

Bacterial kidney disease is frequently characterized internally by a large edematous kidney that may appear gray and corrugated. The kidney often exhibits off-white nodular lesions that vary in size and number (Figure 4). Similar lesions also can occur in other organs such as the liver, spleen and heart, and the spleen may be markedly swollen. Hemorrhages may occur in visceral organs and the abdominal wall. Turbid or serosanguinous fluid is often present in the abdominal and pericardial cavities, and a viscous yellow or blood-tinged fluid may be present in the intestine. An opaque diffuse membranous layer (pseudomembrane) may cover the kidney, liver, spleen, or gonads.

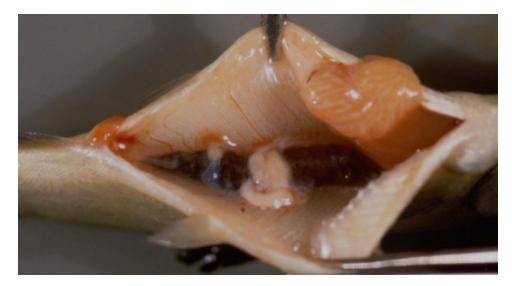

Figure 4. Kidney lesions in a juvenile Chinook affected by BKD. Photo courtesy of Dr. Caroline O'Farrell.

4. Histopathological Changes

Histologically, typical BKD is classified as a systemic, chronic granulomatous inflammatory disease, characterized by a proliferation of macrophages and fibroblasts in areas of infection. The granulomas may be discrete or diffuse (Figure 5); granulomatous lesions in Pacific salmon often have poorly defined borders, whereas those in Atlantic salmon may be more encapsulated by fibrotic tissue (Evelyn 1993). Central areas of necrosis, surrounded by epithelioid macrophages, fibrosis, and infiltrating lymphocytes, are common in older granulomas. Pseudomembranes formed over the capsules of organs are comprised of thin layers of fibrin and collagen with trapped phagocytes and bacteria. A common lesion in the renal kidney is membranous glomerulopathy / glomerulonephritis, hyaline thickening of the glomerular basement membrane linked to subendothelial deposition of antigen-antibody complexes in the glomeruli. Localized *R. salmoninarum* infections, restricted to tissues such as the eye or postorbital tissues, central nervous system, or skin and fins, are also characterized by granulomatous or pyogranulomatous lesions in affected tissues.

Giemsa or Gram staining of infected tissue sections (Figure 6 and Figure 7) reveals both extracellular bacteria and bacteria within macrophages. Disruption and lysis of melanomacrophages in kidney and spleen tissues, resulting in dispersal of pigment in tissues, is a common histopathological characteristic of BKD. In Figure 5, for example, intact melanomacrophages with dense brown-black cytoplasmic pigment are prominent around the edges of the focal BKD granuloma shown in the upper photo, whereas dispersed, lighter brown pigment is more evident in some areas of the diffuse granulomatous lesion shown in the lower photo

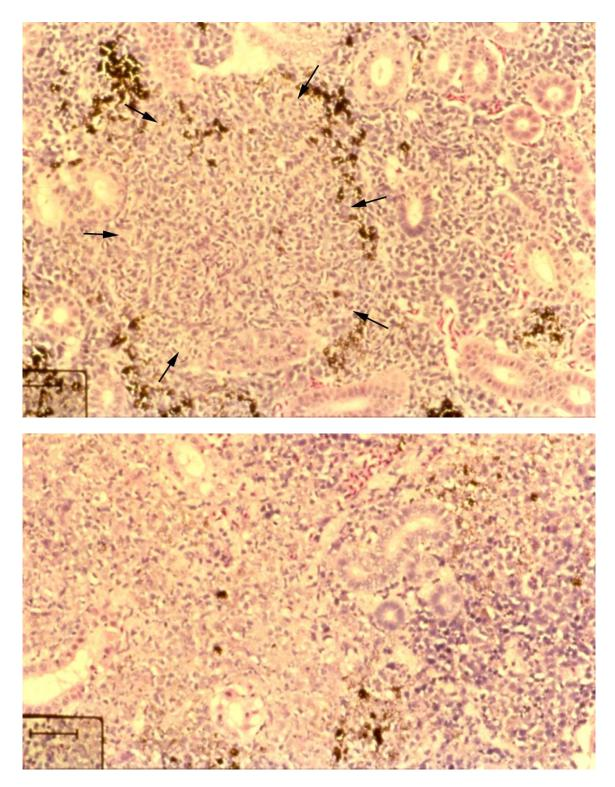

Figure 5. Focal (top photo, arrows) and diffuse (bottom photo) granulomas in the posterior kidney of juvenile Chinook salmon with BKD. Hematoxylin and eosin stain; scale bars = 50 µm. Photos courtesy of Dr. Caroline O'Farrell.

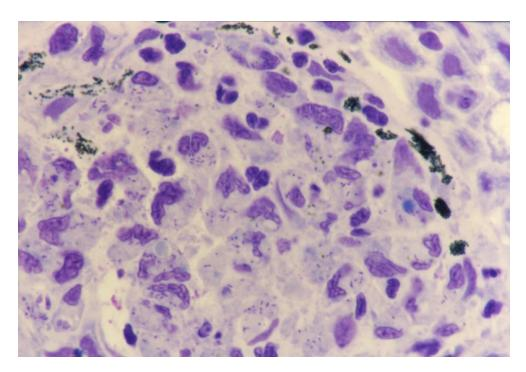

Figure 6. Histological section of a skin lesion of a juvenile Chinook salmon infected with *R*. *salmoninarum*. Most of the small rod-shaped *R. salmoninarum* are visible within the cytoplasm of macrophages. The bacteria are purple-blue in this Giemsa-stained preparation, in contrast to the black melanin granules.

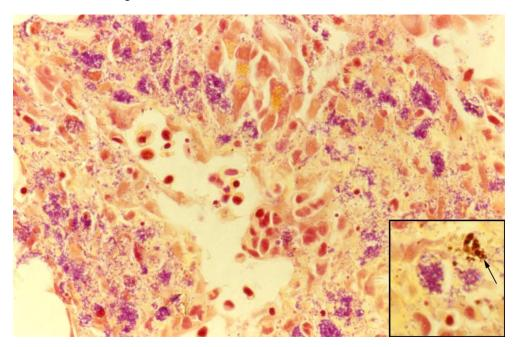

Figure 7. Gram-stained histological section of pancreatic tissue of a juvenile Chinook salmon with systemic BKD. *R. salmoninarum* cells are present extracellularly and intracellularly within macrophages. Note the color difference between the gram-positive (purple-blue) bacteria and the brown-black melanin granules (arrow, inset). Procedures are available for bleaching of melanin in tissue sections to allow easier observation of bacteria (Bruno and Poppe 1996).

E. Disease Diagnostic Procedures

1. Presumptive Diagnosis

The diagnostic procedures described in this section are for use with samples from clinically diseased fish. For screening and confirmatory tests to be used for fish health inspections, please refer to Chapter 3.5. Smears or histological sections of infected tissue should contain numerous small, gram-positive, non-acid-fast diplobacilli that occur both intracellularly and extracellularly (Figure 7). The organism should fail to grow on TSA at 20°C, even when extended incubation periods (e.g. 2 weeks) are used.

2. Confirmatory diagnosis

Bacteriological culture can confirm the presence of live bacteria in a sample, but must followed by further biochemical, immunological or molecular testing as described below to establish bacterial identity. Several immunological tests to confirm the presence of cellular or soluble antigens of R. salmoninarum have been reported, including immunodiffusion (Chen et al. 1974), the fluorescent antibody test (FAT; Bullock and Stuckey 1975; Bullock et al. 1980), staphylococcal coagglutination (Kimura and Yoshimizu 1981), counterimmunoelectrophoresis (Cipriano et al. 1985), immunoblot (Western blot; Turaga et al. 1987; Rockey et al. 1991), the semi-quantitative enzyme-linked immunosorbent assay (ELISA; Pascho and Mulcahy 1987; Pascho et al. 1987; Turaga et al. 1987; Pascho et al. 1991) and several qualitative enzyme immunoassays (Sakai et al. 1987a and b, 1989). One is encouraged to review several of the published reports describing comparative abilities of these tests to confirm the presence of BKD (e.g. Kimura and Yoshimizu 1981; Cipriano et al. 1985; Dixon 1987; Pascho et al. 1987, Sakai et al. 1987a and b, 1989; Pascho et al. 2002; Elliott et al. 2013). More recently, polymerase chain reaction (PCR) techniques have been developed to confirm the presence of unique R. salmoninarum nucleic acid sequences. The strengths and weaknesses of conventional (non-quantitative) PCR compared with other R. salmoninarum diagnostic techniques are reviewed by Pascho et al. (2002), and Elliott et al. (2013) compared both conventional and quantitative PCR to several other diagnostic methods. The most widely used procedures for confirming the presence of *R. salmoninarum* in clinically diseased fish are those described below.

- a. Bacterial kidney disease can be diagnosed by a direct FAT (DFAT, Bullock et al. 1980) or indirect FAT (IFAT, Bullock and Stuckey 1975) applied to fresh, formalin-fixed, or frozen infected tissues. Procedures for FAT staining of tissue smears are described in Section 2, 3.8.E "Fluorescent Antibody Test (FAT)." The quality of the preparations and consequent sensitivity of the test may be enhanced by homogenization of kidney tissue samples prior to smear preparation and treating smears with a solvent (xylene or acetone for 1 to 2 minutes followed by a tap water rinse) on the same day as staining (Cvitanich 1994). The use of a counterstain such as Evans blue (Cvitanich 1994), Eriochrome black T (Pascho et al. 1987), or rhodamine (Anderson 1990) can reduce background fluorescence or provide background contrast in tissue smears.
- b. The ELISA also can be used to diagnose BKD. Fresh or frozen tissues or blood plasma from infected fish are used. Procedures for ELISAs using polyclonal antisera (e.g. Pascho and Mulcahy 1987; Pascho et al. 1987, 1991; Gudmundsdóttir et al. 1993; Meyers et al. 1993; Olea et al. 1993; Jansson et al. 1996) and monoclonal antibodies (e.g. Turaga et al. 1987; Rockey et al. 1991; Hsu et al. 1991) have been developed. Commercially prepared ELISA reagents are available for use in some ELISA procedures. A polyclonal antibody ELISA procedure for *R. salmoninarum* antigen detection is described in Appendix 1 to this chapter.
- c. The kidney disease bacterium can be cultured from fresh tissues or body fluids and then shown to be identical to *R. salmoninarum* by biochemical (Austin et al. 1983; Goodfellow et al. 1985;

Bruno and Munro 1986), immunological or molecular testing. The culture medium for primary isolation of the bacterium should include cysteine and serum; the most commonly used media are variations of KDM2 medium (Evelyn 1977). Although it has been reported that charcoal can be substituted for the serum component in KDM2 medium (Daly and Stevenson 1985), this may reduce the effectiveness of the medium for *R. salmoninarum* isolation from fish kidney tissues (Gudmundsdóttir et al. 1991). Antimicrobial agents can be added to KDM2 medium to inhibit the growth of other organisms present in the samples (SKDM; Austin et al. 1983). The formulation of SKDM is described on Section 2, 2.3.A.2 "Selective Kidney Disease Medium-2 (SKDM-2) (Austin, et.al.1983)." The optimal incubation temperature is 15°C and extended incubations (up to 12 weeks or more) have been recommended (Benediktsdóttir et al. 1991). The use of a nurse culture (Evelyn et al., 1989) or a medium supplemented with spent growth medium (Evelyn et al. 1990) has been reported to accelerate the growth of *R. salmoninarum*. Metabolite(s) released into a medium by *R. salmoninarum* might provide growth initiating factor(s) (Evelyn et al. 1990) or detoxifying factors (Teska 1994). Homogenization of tissue prior to culture may facilitate release of *R. salmoninarum* from granulomatous lesions (Faisal et al. 2010).

d. Several polymerase chain reaction (PCR) procedures, which incorporate the enzymatic amplification of specific unique nucleic acid fragments, have been developed for *R. salmoninarum* diagnosis. Various non-quantitative PCR procedures have been described for the detection of *R. salmoninarum* in a variety of fish samples, including: kidney tissue (Léon et al. 1994; McIntosh et al. 1996; Miriam et al. 1997; Chase and Pascho 1998; Rhodes et al. 1998; Cook and Lynch 1999), ovarian fluid (Magnússon et al. 1994; Miriam et al. 1997; Pascho et al. 1998; Rhodes et al. 1998; Cook and Lynch 1999), blood (Rhodes et al. 1998), whole fry (Rhodes et al. 1998), and eggs (Brown et al. 1994; Rhodes et al. 1998). More recently, real-time quantitative PCR (qPCR) assays have been developed to enable both detection and quantification of *R. salmoninarum* DNA (Powell et al. 2005; Chase et al. 2006; Rhodes et al. 2006; Bruno et al. 2007; Jansson et al. 2008). Nested and quantitative PCR procedures for *R. salmoninarum* detection are described in Section 2, 3.5 "*Renibacterium salmoninarum* (Bacterial Kidney Disease, BKD)".

F. Procedures for Detecting Subclinical Infections

Monitoring of moribund fish in seemingly healthy stocks can be done by the FAT, by the ELISA, by culture, or by PCR. In critical situations, the use of more than one technique for *R. salmoninarum* detection is recommended. For standard methodology for fish health inspections, please refer to Chapter 3.5.

Some ELISAs have proven sensitive enough to detect the presence of low levels of *R. salmoninarum* antigens in asymptomatic fish in a population (Pascho et al. 1987; 1991) and are suitable for large-scale population screening. For detection of *R. salmoninarum* in fish kidney tissue, certain PCR procedures have been reported to have sensitivity equal to or greater than FAT or ELISA (Chase and Pascho 1998; Chase et al. 2006; Jansson et al. 2008), and sensitivity equal to or greater than culture (McIntosh et al. 1996; Miriam et al. 1997; Cook and Lynch 1999). The viability of *R. salmoninarum* can be determined by culture. Enhancement techniques such as the use of nurse cultures or supplementation of a medium with spent growth medium (*R. salmoninarum* metabolite) may be necessary to detect the bacterium in asymptomatic fish (Evelyn et al. 1989; 1990). Other methods to increase the sensitivity of *R. salmoninarum* culture include homogenization of tissue in saline diluent and use of a large inoculum on culture plates (Faisal et al. 2010), or centrifugation of homogenized and diluted tissue, followed by discard of the supernatant and resuspension of the tissue pellet in diluent for plate culture (Jansson et al. 1996; Elliott et al. 2013). The FAT, ELISA, and many PCR procedures cannot distinguish viable from non-

viable *R. salmoninarum*. However, non-quantitative and quantitative reverse transcription PCRs (RT-PCR) have been developed for the detection of viable or recently killed cells of *R. salmoninarum* (Magnússon et al. 1994; Cook and Lynch 1999; Suzuki and Sakai 2007; Halaihel 2009). These PCRs detect specific sequences of *R. salmoninarum* messenger RNA (mRNA), which has a very short half-life.

Examination of spawning fish is recommended. The bacterium can be transmitted vertically, and the expression of infections is often enhanced at spawning. The ELISA is a useful test for detecting and quantifying *R. salmoninarum* antigen in tissues such as the kidney and spleen and in the blood plasma of fish that cannot be sacrificed (Pascho et al. 1987). However, both polyclonal antibody ELISAs (Pascho et al. 1991; 1998) and monoclonal antibody ELISAs (Griffiths et al. 1996) may be unreliable for detecting antigens of the bacterium in ovarian fluid. In contrast, some PCR procedures have been reported to detect low numbers of R. salmoninarum in the ovarian fluid (Pascho et al. 2002); one such procedure is described in Section 2, 3.5.B.2 "Nested Polymerase Chain Reaction (PCR) for Confirmation of R. salmoninarum DNA." A drawback of many PCR procedures for R. salmoninarum detection is that they are not quantitative, but more recently developed real-time PCRs allow quantification of R. salmoninarum in tissues and ovarian fluid within the operating range of the assays (see e.g. Elliott et al. 2013). The membrane filtration-FAT (Elliott and Barila 1987; Elliott and McKibben 1997), in which bacteria are concentrated on 0.2 μ m polycarbonate filters prior to FAT staining, is useful for enumeration of R salmoninarum in ovarian fluid. Although FAT staining of smears of material pelleted by centrifugation from ovarian fluid is frequently used instead of the MF-FAT for R. salmoninarum detection, the smear FAT (S-FAT) is not reliable for detection and quantification of *R. salmoninarum* in ovarian fluid when bacterial concentrations are low (Armstrong 1989; Elliott and McKibben 1997). Because of its greater sensitivity and quantitative ability, the MF-FAT is preferable to the S-FAT for use in critical situations requiring the detection of low numbers of bacteria ($<2.4 \times 10^3$ cells/mL; Elliott and McKibben 1997).

The nested and quantitative PCR tests described in Section 2, 3.5 have been tested for non-lethal detection of bacterial DNA in mucus, gill and fin tissue (Elliott et al. 2015). Quantitative PCR applied to mucus scrapes was the only assay / sample combination demonstrating estimates of both diagnostic sensitivity and specificity > 90% during testing.

G. Procedures for Determining Prior Exposure to the Etiological Agent

The antibody response of fish to *R. salmoninarum* infection has been reported to be variable (Bruno 1987). The measurement of antibody response is therefore not considered a reliable means of determining prior exposure to the pathogen. Conversely, the detection of *R. salmoninarum* antigen in fish by ELISA testing is not a reliable indication of an active infection, as antigens of killed *R. salmoninarum* can persist for more than three months in fish (Pascho et al. 1997).

H. Procedures for Transportation and Storage of Samples to Ensure Maximum Viability and Survival of the Etiological Agent

Samples that are to be cultured should be stored under refrigeration (10°C or lower, but not frozen) and inoculated into the appropriate culture medium within 72 hours. Samples for ELISA testing should be refrigerated if they are to be analyzed within 24 hours of collection, or frozen if longer storage is necessary. Freezing of ELISA samples at -20°C is acceptable but freezing at colder temperatures (-70°C) is desirable for retention of the antigens during prolonged storage. Samples for the FAT should be treated in the same manner as samples for the ELISA. If tissue smears are prepared on slides and the slides are not examined within one week, they should be stored under refrigeration until FAT staining is done.

References

- Anderson, D. P. 1990. Fluorescent Antibody Test. Pages 1-8 in J. S. Stolen, T. C. Fletcher, D. P. Anderson, B. S. Roberson, and W. B. van Muiswinkel, editors. Techniques in Fish Immunology. SOS Publications, Fair Haven, New Jersey.
- Armstrong, R. D., S. W. Martin, T. P. T. Evelyn, B. Hicks, W. J. Dorward, and H. W. Ferguson. 1989. A field evaluation of an indirect fluorescent antibody-based broodstock screening test used to control the vertical transmission of *Renibacterium salmoninarum* in chinook salmon (*Oncorhynchus tshawytscha*). Canadian Journal of Veterinary Research 53: 385-389.
- Austin, B., T. M. Embley, and M. Goodfellow. 1983. Selective isolation of *Renibacterium salmoninarum*. FEMS Microbiology Letters 17: 111-114.
- Bell, G. R., R. W. Hoffmann, and L. L. Brown. 1990. Pathology of experimental infections of the sablefish Anoploma fimbria (Pallas), with Renibacterium salmoninarum, the agent of bacterial kidney disease in salmonids. Journal of Fish Diseases 13: 355–367.
- Benediktsdóttir, E., S. Helgason, and S. Gudmundsdóttir. 1991. Incubation time for the cultivation of *Renibacterium salmoninarum* from Atlantic salmon, *Salmo salar* L. Journal of Fish Diseases 14: 97-102.
- Brown, L. L., G. K. Iwama, T. P. T. Evelyn, W. S. Nelson, and R. P. Levine. 1994. Use of the polymerase chain reaction (PCR) to detect DNA from *Renibacterium salmoninarum* within individual salmon eggs. Diseases of Aquatic Organisms 18: 165-171.
- Bruno, D. W. 1987. Serum agglutinating titres against *Renibacterium salmoninarum* the causative agent of bacterial kidney disease, in rainbow trout, *Salmo gairdneri* Richardson, and Atlantic salmon, *Salmo salar* L. Journal of Fish Biology 30: 327-334.
- Bruno, D. W., and A. L. S. Munro. 1986. Uniformity in the biochemical properties of *Renibacterium* salmoninarum isolates obtained from several sources. FEMS Microbiology Letters 33: 247-250.
- Bruno, D. W., and T. T. Poppe. 1996. A Colour Atlas of Salmonid Diseases. Academic Press, London. 194 pp.
- Bruno, D., B. Collet, A. Turnbull, R. Kilburn, A. Walker, D. Pendrey, A. McIntosh, K. Urquhart, and G. Taylor. 2007. Evaluation and development of diagnostic methods for *Renibacterium salmoninarum* causing bacterial kidney disease (BKD) in the UK. Aquaculture 269:114-122.
- Bruno, D. W., P. A. Noguera, and T. T. Poppe. 2013. A Colour Atlas of Salmonid Diseases. 2nd edition. Springer, London. 211 pp.
- Bullock, G. L., and R. L. Herman. 1988. Bacterial kidney disease of salmonid fishes caused by *Renibacterium salmoninarum*. Fish Disease Leaflet No. 78. U. S. Fish and Wildlife Service, Washington, D.C. 10 pp.
- Bullock, G. L., and H. M. Stuckey. 1975. Fluorescent antibody identification and detection of the *Corynebacterium* causing kidney disease of salmonids. Journal of the Fisheries Research Board of Canada 32: 2224-2227.

- Bullock, G. L., B. R. Griffin, and H. M. Stuckey. 1980. Detection of *Corynebacterium salmoninus* by direct fluorescent antibody test. Canadian Journal of Fisheries and Aquatic Sciences 37: 719-721.
- Chase, D. M., and R. J. Pascho. 1998. Development of a nested polymerase chain reaction for amplification of a sequence of the p57 gene of *Renibacterium salmoninarum* that provides a highly sensitive method for the detection of the bacterium in salmonid kidney. Diseases of Aquatic Organisms 34: 223-229.
- Chase, D. M., D. G. Elliott, and R. J. Pascho. 2006. Detection and quantification of *Renibacterium* salmoninarum DNA in salmonid tissues by real-time quantitative polymerase chain analysis. Journal of Veterinary Diagnostic Investigation 34: 223-229.
- Chen, P. K., G. L. Bullock, H. M. Stuckey, and A. C. Bullock. 1974. Serological diagnosis of corynebacterial kidney disease of salmonids. Journal of the Fisheries Research Board of Canada 31: 1939-1940.
- Cipriano, R. C., C. E. Starliper, and J. H. Schachte. 1985. Comparative sensitivities of diagnostic procedures used to detect bacterial kidney disease in salmonid fishes. Journal of Wildlife Diseases 21: 144-148.
- Cook, M., and W. H. Lynch. 1999. A sensitive nested reverse transcriptase PCR assay to detect viable cells of the fish pathogen *Renibacterium salmoninarum* in Atlantic salmon (*Salmo salar* L.). Applied and Environmental Microbiology 65: 3042-3047.
- Cvitanich, J. D. 1994. Improvements in the direct fluorescent-antibody technique for the detection, identification, and quantification of *Renibacterium salmoninarum* in salmonid kidney smears. Journal of Aquatic Animal Health 6:1-12.
- Daly, J. G., and R. M. W. Stevenson. 1988. Inhibitory effects of salmonid tissue on the growth of *Renibacterium salmoninarum*. Diseases of Aquatic Organisms 4: 169-171.
- Dixon, P. F. 1987. Comparison of serological techniques for the identification of *Renibacterium* salmoninarum. Journal of Applied Ichthyology 3: 131-138.
- Eissa, A. E., E. E. Elsayed, R. McDonald, and M. Faisal. 2006. First record of *Renibacterium salmoninarum* in the sea lamprey (*Petromyzon marinus*). Journal of Wildlife Diseases 42: 556-560.
- Elliott, D. G. 2017. *Renibacterium salmoninarum*. Pages 286-297 *in* P. T. K. Woo and R. C. Cipriano, editors. Fish Viruses and Bacteria: Pathobiology and Protection. CABI, Wallingford, UK.
- Elliott, D. G., and T. Y. Barila. 1987. Membrane filtration-fluorescent antibody staining procedure for detecting and quantifying *Renibacterium salmoninarum* in coelomic fluid of chinook salmon (*Oncorhynchus tshawytscha*). Canadian Journal of Fisheries and Aquatic Sciences 44:2 06-210.
- Elliott, D. G., and C. L. McKibben. 1997. Comparison of two fluorescent antibody techniques (FATs) for detection and quantification of *Renibacterium salmoninarum* in coelomic fluid of spawning chinook salmon *Oncorhynchus tshawytscha*. Diseases of Aquatic Organisms 30: 37-43.
- Elliott, D. G., R. J. Pascho, and G. L. Bullock. 1989. Developments in the control of bacterial kidney disease of salmonid fishes. Diseases of Aquatic Organisms 6: 201-215.

- Elliott, D. G., R. J. Pascho, and A. N. Palmisano. 1995. Brood stock segregation for the control of bacterial kidney disease can affect mortality of progeny chinook salmon (*Oncorhynchus tshawytscha*) in seawater. Aquaculture 132: 133-144.
- Elliott, D. G., L. J. Applegate, A. L. Murray, M. K. Purcell, and C. L. McKibben. 2013. Bench-top validation testing of selected immunological and molecular *Renibacterium salmoninarum* diagnostic assays by comparison with quantitative bacteriological culture. Journal of Fish Diseases 36: 779-809.
- Elliott, D. G., G. D. Wiens, K. L. Hammell, and L. D. Rhodes. 2014. Vaccination against bacterial kidney disease. Pages 255-272 in R. Gudding, A. Lillehaug, and Ø. Evensen, editors. Fish Vaccination. Wiley-Blackwell, Oxford.
- Elliott, D. G., C. L. McKibben, C. M. Conway, M. K. Purcell, D. M. Chase, and L. J. Applegate. 2015. Testing of candidate non-lethal sampling methods for detection of *Renibacterium salmoninarum* in juvenile Chinook salmon *Oncorhynchus tshawytscha*. Diseases of Aquatic Organisms 114: 21-43.
- Evelyn, T. P. T. 1977. An improved growth medium for the kidney disease bacterium and some notes on using the medium. Bulletin de l'Office International des Epizooties 87: 511- 513.
- Evelyn, T. P. T. 1988. Bacterial Kidney Disease in British Columbia, Canada: Comments on its Epizootiology and Methods for its Control in Fish Farms. Pages 51-57 in AQUA NOR 87 Trondheim International Conference, Norske Fiskeoppdretteres Forening-Fiskeoppdretternes Salgslag A/L, Trondheim, Norway.
- Evelyn, T.P.T. 1993. Bacterial kidney disease BKD. Pages 177-195 *in* V. Inglis, R. J. Roberts, and N. R. Bromage, editors. Bacterial Diseases of Fish. Halsted Press, New York.
- Evelyn, T. P. T., L. Prosperi-Porta, and J. E. Ketcheson. 1986. Experimental intra-ovum infection of salmonid eggs with *Renibacterium salmoninarum* and vertical transmission of the pathogen with such eggs despite their treatment with erythromycin. Diseases of Aquatic Organisms 1: 197-202.
- Evelyn, T. P. T., G. R. Bell, L. Prosperi-Porta, and J. E. Ketcheson. 1989. A simple technique for accelerating the growth of the kidney disease bacterium *Renibacterium salmoninarum* on a commonly used culture medium (KDM2). Diseases of Aquatic Organisms 7:231-234.
- Evelyn, T. P. T., L. Prosperi-Porta, and J. E. Ketcheson. 1990. Two new techniques for obtaining consistent results when growing *Renibacterium salmoninarum* on KDM2 culture medium. Diseases of Aquatic Organisms 9: 209-212.
- Faisal, M., A. E. Eissa, and C. E. Starliper. 2010. Recovery of *Renibacterium salmoninarum* from naturally infected salmonine stocks in Michigan using a modified culture method. Journal of Advanced Research 1: 95-102.
- Ferguson, H. W., editor. 2006. Systemic Pathology of Fish: A Text and Atlas Tissues in Teleosts and Their Responses in Disease. 2nd edition. Scotian Press, London. 366 pp.
- Fryer, J. L. and C. N. Lannan. 1993. The history and current status of *Renibacterium salmoninarum*, the causative agent of bacterial kidney disease in Pacific salmon. Fisheries Research 17: 15-33.

Fryer, J. L., and J. E. Sanders. 1981. Bacterial kidney disease of salmonid fish. Annual Review of

Microbiology 35: 273-298.

- Griffiths, S. G., K. Liska, and W. H. Lynch. 1996. Comparison of kidney tissue and ovarian fluid from broodstock Atlantic salmon for detection of *Renibacterium salmoninarum*, and use of SKDM broth culture with Western blotting to increase detection in ovarian fluid. Diseases of Aquatic Organisms 24: 3-9.
- Goodfellow, M., T. M. Embley, and B. Austin. 1985. Numerical taxonomy and ememded description of *Renibacterium salmoninarum*. Journal of General Microbiology 131: 2739-2752.
- Gudmundsdóttir S., S. Helgason, and E. Benediktsdóttir. 1991. Comparison of the effectiveness of three different growth media for primary isolation of *Renibacterium salmoninarum* from Atlantic salmon, *Salmo salar* L., broodfish. Journal of Fish Diseases 14: 89-96.
- Gudmundsdóttir S., E. Benediktsdóttir, and S. Helgason. 1993. Detection of *Renibacterium salmoninarum* in salmonid kidney samples: a comparison of results using double-sandwich ELISA and isolation on selective medium. Journal of Fish Diseases 16: 185-195.
- Halaihel, N., D. D. Vendrell, I. Ruiz-Zarzuela, I. de Blas, J. L. Alonso, O. Gironés, T. Pérez, and J. L. Muzquiz. Journal of Microbiological Methods 76: 75-80.
- Hsu, H.-M., P. R. Bowser, and J. H. Schachte. 1991. Development and evaluation of a monoclonalantibody-based enzyme-linked immunosorbent assay for the diagnosis of *Renibacterium salmoninarum* infection. Journal of Aquatic Animal Health 3: 168-175.
- Jansson, E., T. Høngslo, J. Höglund, and O. Ljungberg. 1996. Comparative evaluation of bacterial culture and two ELISA techniques for the detection of *Renibacterium salmoninarum* antigens in salmonid kidney tissues. Diseases of Aquatic Organisms 27: 197-206.
- Jansson, E., L. Lindberg, E. Säker, and A. Aspán. 2008. Diagnosis of bacterial kidney disease by detection of *Renibacterium salmoninarum* by real-time PCR. Journal of Fish Diseases 31: 755-763.
- Jones, D. T., C. M. Moffitt, and K. K. Peters. 2007. Temperature-mediated differences in bacterial kidney disease expression and survival in *Renibacterium salmoninarum*-challenged bull trout and other salmonids. North American ZJournal of Fisheries Management 27: 695-706.
- Kimura, T., and M. Yoshimizu. 1981. A coagglutination test with antibody-sensitized staphylococci for rapid and simple diagnosis of bacterial kidney disease (BKD). Developments in Biological Standardization 49: 135-148.
- Léon, G., N. Maulén, J. Figueroa, J. Villanueva, C. Rodríguez, M. I. Vera, and M. Krauskopf. 1994. A PCR-based assay for the identification of the fish pathogen *Renibacterium salmoninarum*. FEMS Microbiology Letters 115: 131-136.
- Magnússon, H. B., Ó. H. Fridjónsson, Ó. S. Andrésson, E. Benedictsdóttir, S. Gudmundsdóttir, and V. Andrésdóttir. 1994. *Renibacterium salmoninarum*, the causative agent of bacterial kidney disease in salmonid fish, detected by nested reverse transcription-PCR of 16s rRNA sequences. Applied and Environmental Microbiology 60: 4580-4583.
- McIntosh, D., P. G. Meaden, and B. Austin. 1996. A simplified PCR-based method for the detection of *Renibacterium salmoninarum* utilizing preparations of rainbow trout (*Oncorhynchus mykiss*,

Walbaum) lymphocytes. Applied and Environmental Microbiology 62: 3929-3932.

- Meyers, T. R., S. Short, C. Farrington, K. Lipson, H. J. Geiger, and R. Gates. 1993. Establishment of a negative-positive threshold optical density value for the enzyme-linked immunosorbent assay (ELISA) to detect soluble antigen of *Renibacterium salmoninarum* in Alaskan Pacific salmon. Diseases of Aquatic Organisms 16: 191-197.
- Miriam, A., S. G. Griffiths, J. E. Lovely, and W. H. Lynch. 1997. PCR and probe-PCR assays to monitor broodstock Atlantic salmon (*Salmo salar* L.) ovarian fluid and kidney tissue for presence of DNA of the fish pathogen *Renibacterium salmoninarum*. Journal of Clinical Microbiology 35: 1322-1326.
- Nagai, T., and Y. Iida. 2002. Occurrence of bacterial kidney disease in cultured ayu. Fish Pathology 37: 77-81.
- Olea, I., D. W. Bruno, and T. S. Hastings. 1993. Detection of *Renibacterium salmoninarum* in naturally infected Atlantic salmon, *Salmo salar* L., and rainbow trout, *Oncorhynchus mykiss* (Walbaum) using an enzyme-linked immunosorbent assay. Aquaculture 116: 99-110.
- Pascho, R. J., and D. Mulcahy. 1987. Enzyme-linked immunosorbent assay for a soluble antigen of *Renibacterium salmoninarum*, the causative agent of bacterial kidney disease. Canadian Journal of Fisheries and Aquatic Sciences 44: 183-191.
- Pascho, R. J., D. G. Elliott, R. W. Mallett, and D. Mulcahy. 1987. Comparison of five techniques for the detection of *Renibacterium salmoninarum* in adult coho salmon. Transactions of the American Fisheries Society 11: 882-890.
- Pascho, R. J., D. G. Elliott, and J. M. Streufert. 1991. Brood stock segregation of spring chinook salmon Oncorhynchus tshawytscha by use of the enzyme-linked immunosorbent assay (ELISA) and the fluorescent antibody technique (FAT) affects the prevalence and levels of *Renibacterium* salmoninarum infection in progeny. Diseases of Aquatic Organisms 12: 25-40.
- Pascho, R. J., T. D. Goodrich, and C. L. McKibben. 1997. Evaluation by enzyme-linked immunosorbent assay (ELISA) of *Renibacterium salmoninarum* bacterins affected by persistence of bacterial antigens. Journal of Aquatic Animal Health 9: 99-107.
- Pascho, R. J., D. Chase, and C. L. McKibben. 1998. Comparison of the membrane filtration-fluorescent antibody test, the enzyme-linked immunosorbent assay, and the polymerase chain reaction to detect *Renibacterium salmoninarum* in salmonid ovarian fluid. Journal of Veterinary Diagnostic Investigation 10: 60-66.
- Pascho, R. J., D. G. Elliott, and D. M. Chase. 2002. Comparison of Traditional and Molecular Methods for Detection of *Renibacterium salmoninarum*. Pages 157-209 in C. O. Cunningham, editor. Molecular Diagnosis of Salmonid Diseases. Kluwer Academic Publishers, Dordrecht, The Netherlands.
- Pirhonen, J., C. B. Schreck, and A. Gannam. 2000. Appetite of Chinook salmon (*Oncorhynchus tshawytscha*) naturally infected with bacterial kidney disease. Aquaculture 189: 1-10.
- Powell, M., K. Overturf, C. Hogge, and K. Johnson. 2005. Detection of *Renibacterium salmoninarum* in Chinook salmon, *Oncorhynchus tshawytscha* (Walbaum), using quantitative PCR. Journal of Fish Diseases 28: 615-622.

- Purcell, M. K., C. L. McKibben, S. Pearman-Gillman, D. G. Elliott, and J. R. Winton. 2016. Effects of temperature on *Renibacterium salmoninarum* infection in Chinook salmon, *Oncorhynchus tshawytscha* (Walbaum). Journal of Fish Diseases 39: 787-798.
- Rhodes, L. D., W. B. Nilsson, and M. S. Strom. 1998. Sensitive detection of *Renibacterium salmoninarum* in whole fry, blood, and other tissues of Pacific salmon by reverse transcription-polymerase chain reaction. Molecular Marine Biology and Biotechnology 7: 270-279.
- Rhodes, L. D., C. Durkin, S. L. Nance, and C. A. Rice. 2006. Prevalence and analysis of *Renibacterium salmoninarum* infection among juvenile Chinook salmon *Oncorhynchus tshawytscha* in North Puget Sound. Diseases of Aquatic Organisms 71: 179-190.
- Rockey, D. D., L. L. Gilkey, G. D. Wiens, and S. L. Kaattari. 1991. Monoclonal antibody-based analysis of the *Renibacterium salmoninarum* p57 protein in spawning chinook and coho salmon. Journal of Aquatic Animal Health 3: 23-30.
- Sakai, M., N. Amaaki, S. Atsuta, and M. Kobayashi. 1987a. Comparative sensitivities of several dot blot methods used to detect bacterial kidney diseases. Journal of Fish Diseases 10: 229-231.
- Sakai, M., G. Koyama, S. Atsuta, and M. Kobayashi. 1987b. Detection of *Renibacterium salmoninarum* by a modified peroxidase-antiperoxidase (PAP) procedure. Fish Pathology 22: 1-5.
- Sakai, M., S. Atsuta, and M. Kobayashi. 1989. Comparison of methods used to detect *Renibacterium salmoninarum*, the causative agent of bacterial kidney disease. Journal of Aquatic Animal Health 1: 21-24.
- Sanders, J. E., K. S. Pilcher, and J. L. Fryer. 1978. Relation of water temperature to bacterial kidney disease in coho salmon (*Oncorhynchus kisutch*), sockeye salmon (*O. nerka*), and steelhead trout (*Salmo* gairdneri). Journal of the Fisheries Research Board of Canada 35: 8-11.
- Suzuki, K., and D. K. Sakai. 2007. Real-time PCR for quantification of viable *Renibacterium salmoninarum* in chum salmon *Oncorhynchus keta*. Diseases of Aquatic Organisms 74: 209-223.
- Teska, J. D. 1994. *In vitro* growth of the bacterial kidney disease organism *Renibacterium salmoninarum* on a nonserum, noncharcoal-based "homospecies-metabolite" medium. Journal of Wildlife Diseases 30: 383-388.
- Traxler, G. S., and G. R. Bell. 1988. Pathogens associated with impounded Pacific herring *Clupea harengus pallasi*, with emphasis on viral erythrocytic necrosis (VEN) and atypical *Aeromonas salmonicida*. Diseases of Aquatic Organisms 5: 93-100.
- Turaga, P. S. D., G. D. Wiens, and S. L. Kaattari. 1987. Analysis of *Renibacterium salmoninarum* antigen production *in situ*. Fish Pathology 22: 209-214.
- Wiens, G. D. 2011. Bacterial kidney disease (*Renibacterium salmoninarum*). Pages 338-374 in P. T. K. Woo and D. W. Bruno, editors. Fish Diseases and Disorders, Volume 3: Viral, Bacterial and Fungal Pathogens. 2nd edition. CABI, Wallingford, UK.
- Wood, E. M., and W. T. Yasutake. 1956. Histopathology of kidney disease in fish. American Journal of Pathology 32: 845-857.

For Further Reading

- Bruno, D. W. 1986. Histopathology of bacterial kidney disease in laboratory infected rainbow trout, *Salmo gairdneri* Richardson, and Atlantic salmon, *Salmo salar* L, with reference to naturally infected fish. Journal of Fish Diseases 9: 523-537.
- Daly, J. G., and R. M. W. Stevenson. 1985. Charcoal agar, a new growth medium for *Renibacterium* salmoninarum. Applied and Environmental Microbiology 50: 868-871.
- Evelyn, T. P. T., J. E. Ketcheson, and L. Prosperi-Porta. 1981. The clinical significance of immunofluorescence-based diagnoses of the bacterial kidney disease carrier. Fish Pathology 15: 293-300.
- Hendricks, J. D., and S. L. Leek. 1975. Kidney disease postorbital lesions in spring chinook salmon (*Oncorhynchus tshawytscha*). Transactions of the American Fisheries Society 104: 805-807.
- Wood, E. M., and W. T. Yasutake. 1956. Histopathology of kidney disease in fish. American Journal of Pathology 32: 845-857.